

## Congenital tracheal stenosis with pulmonary artery sling: 3 case reports and literature review

Yupin Wanichtawewat\*      Nuanchan Prapphal\*  
 Jitladda Deerojanawong\*      Panreuthai Treenawarat\*\*  
 Ajchara Mahayosnan\*\*      Wichai Benjachollamas\*\*\*

**Wanichtawewat Y, Prapphal N, Deerojanawong J, Treenawarat P, Mahayosnan A, Benjachollamas W. Congenital tracheal stenosis with pulmonary artery sling: 3 case reports and literature review. Chula Med J 2003 Jul; 47(7): 419 - 30**

*Pulmonary artery sling is a rare vascular anomaly causing respiratory distress in young infants. It is frequently associated with the anomalies of tracheobronchial tree which may lead to fatal outcome. We reported 3 cases of long-segment tracheal stenosis with left pulmonary artery sling (LPAS). All the 3 cases had presenting symptoms in the first year of life, 2 cases with noisy breathing and 1 case with severe upper airway obstruction and respiratory failure. The investigations performed for diagnosing LPAS and associated tracheal stenosis included plain chest radiographs, barium esophagogram, fiberoptic laryngobronchoscopy, computerized tomography of the chest and pulmonary angiography. One patient who had severe upper airway obstruction and respiratory failure underwent tracheal resection with end-to-end anastomosis and reimplantation of LPAS with a satisfactory outcome. It should be emphasized that complete evaluation of possible associated anomalies is essential for appropriate management in infants with persistent noisy breathing caused by vascular abnormalities.*

**Keywords:** Tracheal stenosis, Pulmonary artery sling.

Reprint request : Wanichtawewat Y, Department of Pediatrics, Faculty of Medicine,  
 Chulalongkorn University, Bangkok 10330, Thailand.

Received for publication. May 20, 2003.

\* Department of Pediatrics, Faculty of Medicine, Chulalongkorn University

\*\* Department of Radiology, Faculty of Medicine, Chulalongkorn University

\*\*\*Department of Surgery, Faculty of Medicine, Chulalongkorn University

ยุพิน วานิชทวีวัฒน์, นवलจันทร์ ปราบพาล, จิตลัดดา ดีโรจนวงศ์, ปานฤทัย ตรีนวรัตน์, อัจฉรา มหายศนันท์, วิชัย เบญจขลมาศ. หลอดลมตีบแต่กำเนิดร่วมกับความผิดปกติของเส้นเลือดปอดซ้าย: รายงานผู้ป่วย 3 รายและทบทวนวรรณกรรม. *จุฬาลงกรณ์เวชสาร* 2546 ก.ค; 47(7): 419 - 30

ความผิดปกติของเส้นเลือดปอดเป็นความผิดปกติแต่กำเนิดที่ก่อให้เกิดอาการผิดปกติทางระบบหายใจในเด็กเล็กที่พบได้ไม่บ่อย แต่มักพบร่วมกับความผิดปกติของหลอดลม ซึ่งอาจทำให้เกิดอาการอุดตันทางเดินหายใจรุนแรงถึงเสียชีวิตได้ ได้รายงานผู้ป่วย 3 รายที่ได้รับการวินิจฉัยว่าเป็นหลอดลมตีบแต่กำเนิดร่วมกับความผิดปกติของเส้นเลือดปอดซ้าย ผู้ป่วยทุกรายแสดงอาการในขวบปีแรก โดยที่ผู้ป่วย 2 รายมีอาการเสียงหายใจดังตั้งแต่แรกเกิด และ 1 รายมีอาการทางเดินหายใจอุดตันร่วมกับภาวะหายใจล้มเหลว การตรวจภาพรังสีปอด, *barium esophagogram*, การส่องกล้องตรวจหลอดลม, *computerized tomography* ของทรวงอก และ *pulmonary angiography* เป็นสิ่งจำเป็นในการวินิจฉัยความผิดปกติทางด้านกายวิภาคของหลอดลมที่ตีบแคบกับเส้นเลือดที่ผิดปกติ ในรายงานนี้มีผู้ป่วย 1 ราย ที่มีอาการทางเดินหายใจส่วนบนตีบรุนแรงจนมีภาวะหายใจล้มเหลว ซึ่งอาการดีขึ้นหลังได้รับการผ่าตัดแก้ไขภาวะหลอดลมตีบ และแก้ไขเส้นเลือดปอดข้างซ้าย โดยไม่มีภาวะแทรกซ้อนหลังผ่าตัด ในการประเมินผู้ป่วยที่สงสัยว่ามีความผิดปกติของเส้นเลือดใหญ่ในทรวงอกร่วมกับหายใจเสียงดังควรตรวจวินิจฉัยเพิ่มเติม เพื่อหาความผิดปกติแต่กำเนิดของหลอดลมที่มักพบร่วมด้วย เพื่อจะได้พิจารณาให้การรักษาที่เหมาะสมและมีประสิทธิภาพต่อไป

Compression of the trachea and bronchi can be caused by developmental abnormalities of pulmonary vessels and major branches of the aorta. These lesions, which generally arise from failure of abnormal regression of one or more segments of the early fetal paired aortic arch system, can produce substantial distortion of the trachea and large bronchi.<sup>(1)</sup>

Left pulmonary artery sling (LPAS) in which the left pulmonary artery arises from the posterior aspect of the right pulmonary artery, courses posteriorly to the right of the trachea and passes between the trachea and esophagus to reach the left hilum (Figure 1), is a rare vascular anomaly that causes respiratory distress in infants. A new classification of LPAS basing upon the level of tracheal bifurcation and the presence or absence of an eparterial right upper lobe bronchus has been proposed.<sup>(2)</sup> LPAS has been considered fatal in infants with an overall mortality of 50%, even after surgical correction.<sup>(3)</sup>



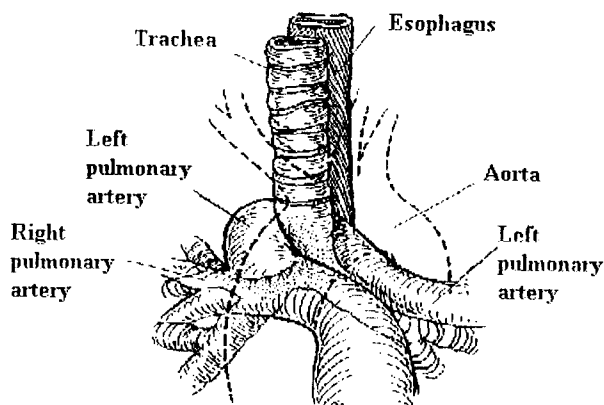

**Figure 1.** Pulmonary artery sling. The left pulmonary artery arises from the right, encircling the trachea and passing between the trachea and esophagus. This produces a right-sided compression of the lower trachea and the right main bronchus.

The LPAS is frequently associated with the anomalies of tracheobronchial tree and congenital cardiac defects. The incidence of associated tracheobronchial tree anomalies is about 40%. These anomalies include abnormal distribution of cartilage in the walls of the trachea and major bronchi, intrinsic stenosis and abnormal branching.<sup>(4)</sup> The incidence of associated cardiovascular anomalies varies from 30-80%.<sup>(4,5)</sup> The most important prognostic factor is associated with the anomalies of tracheobronchial tree, especially a long segment of tracheobronchial stenosis, rather than cardiac defects. Proper evaluation of the associated tracheobronchial anomaly is essential for planning of management in LPAS.<sup>(4-6)</sup>

## Case reports

### Case 1

An 11-month-old Thai-Korean female infant was admitted to King Chulalongkorn Memorial Hospital with a 3-day history of fever, continuous and progressive noisy breathing, productive cough and respiratory distress. The noisy breathing seemed to be associated with the secretions in her throat and was not related to meal or posture. The patient later developed respiratory distress. No history of foreign body aspiration nor chest injury was obtained.

She was normally born in Korea with a birthweight of 3 kg. Significant noisy breathing without respiratory distress had been recognized since 7 months of age. She had pneumonia which required hospitalization at the ages of 7 and 10 months. Her respiratory symptoms became prominent with coryza. However, her growth and development appeared normal.

Physical examination revealed a fully conscious infant with moderate respiratory distress.

The respiratory rate was 42/ min. No pallor, no jaundice and no cyanosis were detected. Chest auscultation revealed good air entry, inspiratory-expiratory stridor, and generalized coarse crepitation. Others findings were unremarkable. Her oxygen saturation on room air was 97 %.

A chest radiograph revealed perihilar infiltrations, wide mediastinum, high level of carina, narrow tracheobroncheal air column and hemivertebra of the seventh cervical spine. Fiberoptic laryngobronchoscopy demonstrated a circumferentially narrow trachea extended from mid-trachea to the carina, with an extraluminal pulsatile compression at left anterolateral aspect of the trachea. Only the 2.2 mm sized fiberoptic bronchoscope could be passed through the stenotic site to the carina. A barium esophagogram showed a focal narrowing of the mid-thoracic esophagus due to an anterior indentation. A computerized tomography of the chest demonstrated an abnormal left pulmonary artery originated from the normal right pulmonary artery. The lower half of the cervical trachea and the entire segment of the intrathoracic trachea were narrow with the internal diameter of 3 mm. The carina was found at T 6-7 level. The hemivertebra of T2 vertebral body was also noted. Pulmonary angiogram confirmed left pulmonary artery originated from right pulmonary artery and crossed anteriorly to esophagus.

The patient was treated with 10-day-course of parenteral antibiotic, supplemental oxygen, nebulized bronchodilator and chest physical therapy. She was afebrile and able to feed a few days later. Her respiratory symptoms gradually subsided in 4 weeks. The patient was rehospitalized one month later because of recurrent pneumonia. However, she

was clinically improved after 2 weeks of the supportive care and then finally went back to Korea.

## Case 2

A previously healthy 6-month-old Thai male infant was admitted to King Chulalongkorn Memorial Hospital for noisy breathing and respiratory distress. Three weeks ago, he was diagnosed as pneumonia which required hospitalization at a provincial hospital for 5 days. His noisy breathing had been noted by his parents since then. It was not related to meal or posture. He was readmitted at the same hospital for his noisy breathing for another week without any improvement. He was then referred to our hospital.

The patient was normally born with a birth-weight of 3.3 kg. No postnatal respiratory problem was noted. His growth and development were normal.

Physical examination revealed an active infant with a respiratory rate of 40/min. He had suprasternal and subcostal retractions. No pallor, no jaundice and no cyanosis were noted. Inspiratory-expiratory stridor and generalized coarse crepitations were detected on chest auscultation. Others were unremarkable. His oxygen saturation on room air was 98%.

A chest radiographs revealed perihilar infiltrations, wide mediastinum, and narrow tracheobronchial air column (Figure 2). A barium esophagogram revealed an anterior indentation of mid-esophagus at the level of T5-T6 (Figure 3). A fiberoptic laryngobronchoscopy demonstrated a circumferential narrowing of the mid-trachea. Only 2.2 mm sized fiberoptic bronchoscope could be passed through the stenotic site. A computerized tomography of the chest demonstrated an abnormal left pulmonary artery originated from the normal right

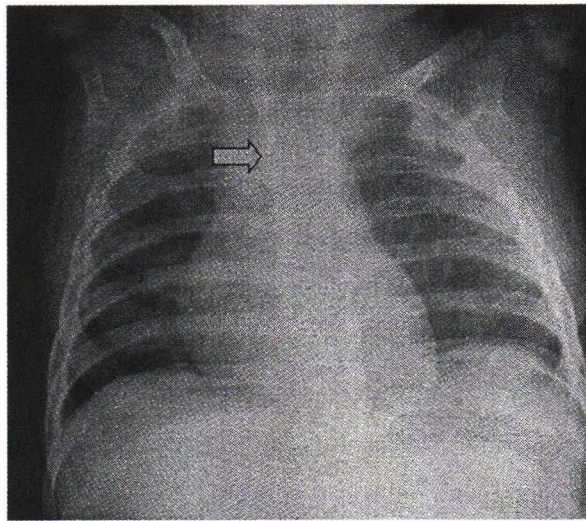

2A

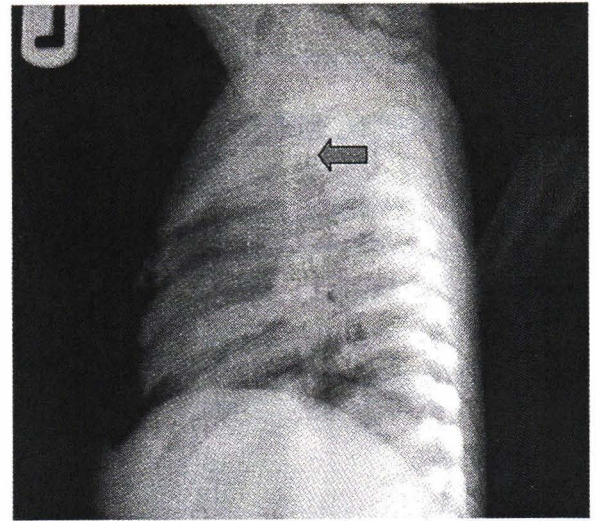

2B

**Figure 2A, 2B.** Chest radiographs in AP (2A) and lateral view (2B) revealed perihilar infiltrations, widening of mediastinum, and poorly identified lower tracheobronchial air column (arrow).



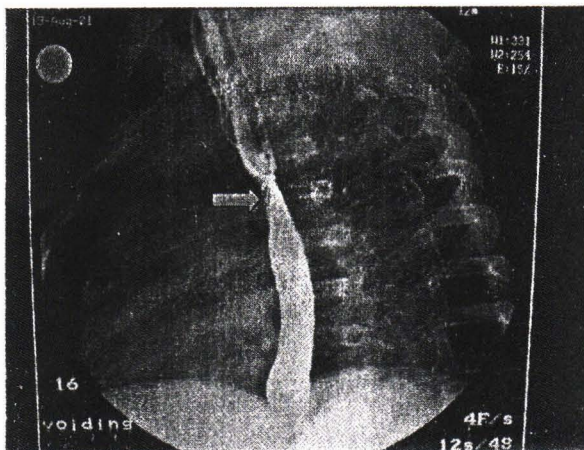

**Figure 3.** Barium esophagogram revealed an extrinsic compression on anterior wall of the mid-esophagus at T5-T6 level (arrow).



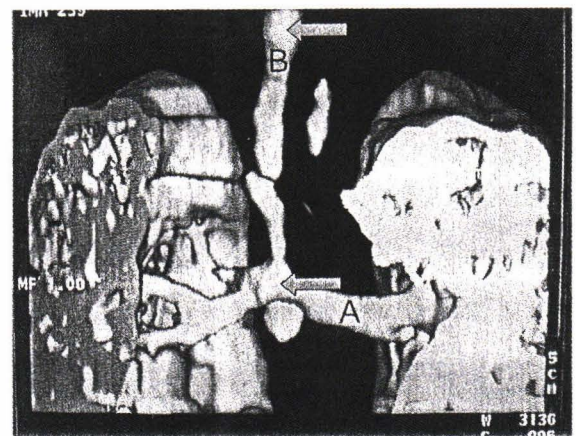

**Figure 4.** Three-dimensional computerized tomography of the chest showed the narrowing segment of the trachea extended from the level of thoracic inlet down to the low-lying tracheal bifurcation at T5-6 level (arrow A) which was lower lying than usual. The cervical trachea was normal (arrow B).

pulmonary artery, coursed to the left between the trachea anteriorly and the esophagus posteriorly. The entire segment of intrathoracic trachea was narrow. The carina was found at the level of T5-6 which was lower than normal. The cervical trachea was normal (Figure 4, 5).





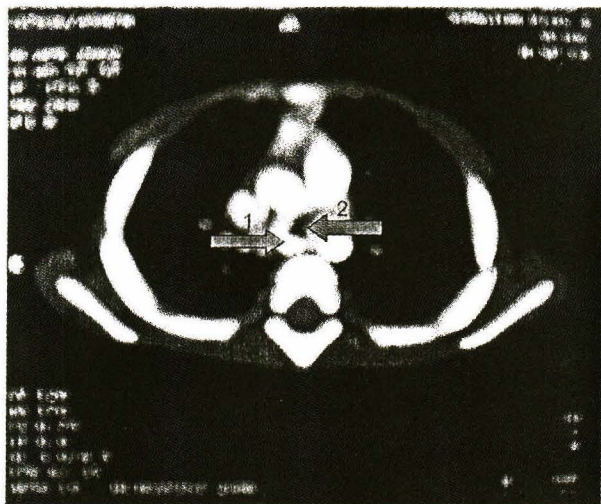

**Figure 5.** Computerized tomography of the chest with contrast revealed abnormal left pulmonary artery (arrow 1) originated from the normal right pulmonary artery, coursed to the left between the trachea (arrow 2) and esophagus.

Supplemental oxygen, nebulized bronchodilator and chest physical therapy were given. His respiratory symptoms were gradually improved and he was discharged after one week. Four months later, he was readmitted with recurrent pneumonia. His respiratory symptoms gradually improved with supportive treatment but inspiratory stridor remained. No respiratory distress was noted during follow-ups and no hospitalization was needed.

### Case 3

A 7-month-old Thai male infant was hospitalized at a provincial hospital with severe croup. He developed respiratory failure and required mechanical ventilation for over a week. Despite being on a very high setting of ventilator and high dose

of neuromuscular blocking agent, he developed progressive hypercapnia (maximum  $\text{PCO}_2$  182 mmHg) and hypoxemia. He was then referred to King Chulalongkorn Memorial Hospital. One day prior to referring, he developed generalized tonic-clonic seizure and hypotension which were treated with anticonvulsant and inotropic drugs, respectively.

His past history was unremarkable except for a noisy breathing since birth which was diagnosed as laryngomalacia at one week of age. His noisy breathing persisted and became worse when he had acute upper respiratory tract infection, his growth and development were normal.

Physical examination revealed an intubated infant with the body temperature of  $36.8^\circ\text{C}$ , blood pressure 115/60 mmHg, pulse rate 130/min and respiratory rate 40/min. Despite being on 100 % oxygen via resuscitating bag, he looked cyanotic with the arterial oxygen saturation of 30 %. Inspiratory-expiratory stridor with poor air entry was heard on chest auscultation. Others were unremarkable.

A chest radiograph revealed perihilar infiltrations, wide mediastinum and narrow tracheobronchial air column. A fiberoptic laryngobronchoscopy demonstrated a circumferential narrow trachea, 2 cm in length (50 % of intrathoracic tracheal length), down to the carina. Only the 2.2 mm sized fiberoptic bronchoscope could be passed through the stenotic part (Figure 6). Both of the main bronchial openings were normal. A computerized tomography of the chest demonstrated an abnormal left pulmonary originated from right pulmonary artery and encircled the lower trachea as well as the right main bronchus. This caused narrowing of the trachea at the level of 2.5 cm. above the carina. Pulmonary angiogram confirmed abnormal





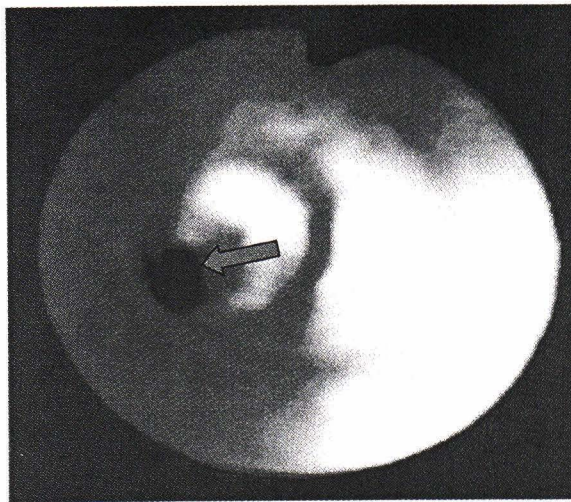

**Figure 6.** Fiberoptic laryngobronchoscopy demonstrated circumferentially narrowing of the tracheal lumen (arrow).

left pulmonary artery from right pulmonary artery aligned posterior to trachea caused a long segment of tracheal stenosis, and secondary pulmonary hypertension.

The patient was strictly put in hyperextended neck position. He required sedative, neuromuscular blocking agents and high setting of mechanical ventilation prior to the surgical correction. Four days later, the operation consisting of tracheal resection with end to end anastomosis, ligation of the patent ductus arteriosus and reimplantation of left pulmonary artery were performed. The postoperative period was uneventful and the mechanical ventilator could be weaned off one week later.

## Discussion

LPAS commonly causes airway obstruction during the first year of life. However asymptomatic cases have been reported in older children and adults.<sup>(3,5,8,9)</sup> More than 50 % of the pediatric cases present with symptoms related to the compression

of the adjacent structures such as tracheobronchial trees and esophagus. Patients may present with stridor or recurrent respiratory infections due to tracheobronchial trees obstruction. Some may have dysphagia and vomiting due to esophageal obstruction. Other symptoms due to associated cardiovascular anomalies are also observed.<sup>(3,10)</sup> The prevalence of asymptomatic LPAS which is much more difficult to be recognized was reported to be greater than 18 %.<sup>(13)</sup> All of our 3 reported cases were diagnosed during infancy period by the symptoms and signs of upper airway obstruction. Associated tracheobronchial and cardiovascular anomalies might lead to the early diagnosis.

Wells *et al.*<sup>(2)</sup> classified LPAS into 2 types basing upon the level of the carina (type 1 T4-5, type 2 T5-6). Each type was further subclassified into two subtypes according to the presence (subtype A) or absence (subtype B) of the eparterial right upper lobe bronchus. This classification is useful for surgical planning. Patients with LPAS type 2 commonly have varying degrees of tracheal stenosis due to abnormal cartilaginous rings and absent tracheal pars membranacea. They also have abnormally low tracheal "bifurcation" (pseudocarina) at the level of T6 with an increased bronchial angles or "inverted T" pattern. The level of the anterior esophageal indentation caused by LPAS is lower in LPAS type 2 when compared to type 1. The incidence of LPAS type 2B is twice when compared to that of type 2A. In our report, all three cases had long segment of tracheal stenosis associated with LPAS type 2.

After the corrective surgery, the survivors usually became asymptomatic while the expired cases were found to have no blood flow through

the reimplanted left pulmonary artery.<sup>(3)</sup> Therefore, postsurgical complication is one of the important prognostic factors.<sup>(14, 15)</sup>

The morbidity and mortality depended primarily on the associated airway and cardiovascular anomalies.<sup>(2, 7, 17-21)</sup> The patients with long-segment tracheal stenosis (the narrowing segment is longer than 30 % of tracheal length) due to complete cartilaginous rings (ring-sling complex) often have the stenotic part extended beyond the contact part with the LPAS. Normal tracheal growth among these patients is impossible. Moreover, the surgical outcome after vascular correction is often unsatisfactory compared to those with isolated stenosis at the point contacted with the LPAS. The associated cardiovascular lesions consisting of 30-80% of the patients were also the important prognostic factors. The lesions included persistent left SVC, atrial and ventricular septum defects, patent ductus arteriosus, tetralogy of Fallot, common ventricle and coarctation of aorta.<sup>(4, 5)</sup> Gastrointestinal malformations such as imperforate anus, biliary atresia and Hirschsprung's disease, were also reported. One of our reported cases had associated patent ductus arteriosus. However, none of them had associated gastrointestinal anomalies. Among the reported associated abnormalities, long segment tracheal stenosis was associated with the high morbidity and mortality.<sup>(5)</sup> Therefore, it is essential to look for the accompanying tracheobronchial anomalies in the patients who have LPAS.

Traditional imaging studies commonly used for diagnosing pulmonary sling include chest radiograph, barium esophagogram, pulmonary angiography and echocardiography. The suggestive

findings of plain radiography include (1) unequal aeration, recurrent pneumonia or atelectasis which is related to the intensity of tracheobronchial compression, (2) mass at the right side of the lower trachea, (3) low left hilum, (4) deviation of the lower trachea and carina to the left and (5) diminished size of the left pulmonary artery branches.

A smooth, round indentation on the anterior wall of the esophagus at the level of the carina demonstrated on lateral and oblique views of barium esophagogram is usually a reliable sign for diagnosing LPAS. However, these findings on the chest roentgenogram and barium esophagogram are nonspecific and can be found in bronchogenic cyst, esophageal duplication and enlarged mediastinal nodes.<sup>(11, 13, 22)</sup>

Pulmonary angiography does not adequately disclose the nature and extent of the airway anomaly or its relationship to LPAS.<sup>(3, 4, 15, 23)</sup> It may be helpful in the cases suspected for associated cardiac anomalies.<sup>(5, 12, 19)</sup> Echocardiography has several limitations in defining the relationship of the vascular structures to the airway. This is due to the limitation of the technique and intrathoracic air interference.<sup>(24, 25)</sup> In many patients, more advanced imaging studies such as helical CT scan of the chest with contrast, electron beam tomography (EBT) or MRI of the chest are needed for the definite diagnosis.

Tracheobronchography was previously considered as an important diagnostic modality for assessing tracheobronchial anomalies. Bronchoscopy is informative in defining airway anatomy and identifying the sites of extrinsic compression. However, both of them can be hazardous in patients with severe respiratory compromise.<sup>(6, 13)</sup> The



diagnosis can currently be established by the non-invasive investigations, such as conventional and helical CT scan of the chest, EBT and MRI of the chest.

To date, there is still no effective treatment in severe tracheal stenosis. Forceful dilation of the trachea may result in splitting of the complete cartilaginous rings but risks for tracheal perforation or restenosis. Short-segment congenital tracheal stenosis can be successfully corrected with tracheal resection and end to end anastomosis. For long – segment congenital tracheal stenosis, there are 3 techniques used for surgical corrections. The first technique is tracheal resection with end-to-end anastomosis. The reconstructed trachea has been experimentally and clinically demonstrated to have satisfactory growth.<sup>(26,27)</sup> However, only 25% to 30% of the entire tracheal length can be resected and successfully end-to-end anastomosed. Too long resected segments risk for excessive tension and suture separation at the anastomotic site.<sup>(28)</sup> In our third reported case, despite having a long –segment tracheal stenosis, he had a satisfactory surgical outcome with this technique. The second technique is tracheal reconstruction with costal cartilage graft<sup>(29)</sup> or pericardial patch.<sup>(30)</sup> These techniques require airway stenting with intubation during the early period of tracheal wound healing. Multiple debridements of the granulation tissue at the graft sites may be required. Necrosis and collapse of the grafts were reported in some patients.<sup>(31, 32)</sup> Reoperation was necessary in 7 of 28 patients in one report.<sup>(33)</sup> The third technique is slide tracheoplasty.<sup>(34)</sup> With this technique, the circumference of the trachea can be doubled, and the cross-sectional area of the tracheal lumen can be quadrupled. The stenotic segment is

shortened by half.<sup>(35)</sup> The reconstructed trachea contains the native cartilages and is lined with normal tracheal epithelium. Therefore, satisfactory subsequent tracheal growth was experimentally and clinically demonstrated.<sup>(36 – 38)</sup>

## Conclusion

Despite being a rare vascular anomaly, LPAS should be considered in infants with persistent noisy breathing which was not related to posture or meals, wide mediastinum and narrow tracheobronchial air column demonstrated on chest x-ray. The narrow airway can be due to the external compression caused by abnormal pulmonary vessels or the associated tracheobronchial anomalies. The symptoms of airway obstruction vary from moderate respiratory distress occurring only during respiratory tract infections to severe airway obstruction and respiratory failure requiring immediate surgical correction as reported in one of our patients. Therefore, early recognition and complete evaluation of the associated tracheobronchial anomalies are essential for appropriate treatment in order to reduce the morbidity and mortality among these patients.

## References

1. Richard DM, John JL. Tracheoesophageal compressive syndromes of vascular origin. In: Arthur EB, Alexander SG, Graeme L, et al, eds. Glenn's Thoracic and Cardiovascular Surgery. 6<sup>th</sup> ed, Stamford Connecticut: Appleton & Lange, 1996: 1095 - 104
2. Wells TR, Gwinn JL, Landing BH, Stanley P. Reconstruction of the anatomy of sling left pulmonary artery: the association of one form

- with bridging bronchus and imperforate anus. Anatomic and diagnostic aspects. *J Pediatr Surg* 1988 Oct; 23(10): 892 - 8
3. Sade RM, Rosenthal A, Fellows K, Castaneda AR. Pulmonary artery sling. *J Thorac Cardiovasc Surg* 1975 Mar; 69(3): 333 - 46
  4. Gikonyo BM, Jue KL, Edwards JE. Pulmonary vascular sling: report of seven cases and review of the literature. *Pediatr Cardiol* 1989; 10: 81 - 90
  5. Baker CL, Idriss FS, Holinger LD, Mavroudis C. Pulmonary artery sling. Results of surgical repair in infancy. *J Thorac Cardiovasc Surg* 1992 Apr; 103(4): 683 - 91
  6. Berdon WE, Baker DH, Wung JT, Chrispin A, Kozlowski K, de Silva M, Bales P, Alford B. Complete cartilage-ring tracheal stenosis associated with anomalous left pulmonary artery: the ring-sling complex. *Radiology* 1984 Jul; 152(1): 57 - 64
  7. Griscom NT, Wohl ME. Dimensions of the growing trachea related to age and gender. *Am J Roentgenol* 1986 Feb; 146(2): 233 - 7
  8. King HA, Walker D. Pulmonary artery sling. *Thorax* 1984 Jun; 39(6): 462 - 5
  9. Westaby S, Dinwiddie R, Chrispin A, Stark J. Pulmonary artery sling in identical twins-report of two cases. *Thorac Cardiovasc Surg* 1984 Jun; 32(3): 182 - 3
  10. Procacci C, Residori E, Bertocco M, Di Benedetto P, Andreis IA, D'Attoma N. Left pulmonary artery sling in the adult: case report and review of the literature. *Cardiovasc Intervent Radiol* 1993 Nov-Dec; 1(6): 388 - 91
  11. Hatten HP Jr, Lorman JG, Rosenbaum HD. Pulmonary sling in the adult. *Am J Roentgenol* 1977 Jun; 128(6): 919 - 21
  12. Stone DN, Bein ME, Garris JB. Anomalous left pulmonary artery : two new adult cases. *Am J Roentgenol* 1980 Dec; 135(6): 1259 - 63
  13. Dupuis C, Vaksman G, Pemot C, Gerard R, Martinez J, Van Egmond H. Asymptomatic form of left pulmonary artery sling. *Am J Cardiol* 1988 Jan 1; 61(1): 177 - 81
  14. Phillips RR, Culham JA. Pulmonary artery sling and hypoplastic right lung: diagnostic appearances using MRI. *Pediatr Radiol* 1993; 23(2):117 - 9
  15. Han BK, Dunbar JS, Bove K, Rosenkrantz JG. Pulmonary vascular sling with tracheobronchial stenosis and hypoplasia of the right pulmonary artery. *Pediatr Radiol* 1980 Feb; 9(2):113 - 5
  16. Newman B, Meza MP, Towbin RB, Nido PD. Left pulmonary artery sling: diagnosis and delineation of associated tracheobronchial anomalies with MR. *Pediatr Radiol* 1996 Sep; 26(9): 661 - 8
  17. Koopot R, Nikaidon H, Idriss FS. Surgical management of anomalous left pulmonary artery causing tracheobronchial obstruction. Pulmonary artery sling. *J Thorac Cardiovasc Surg* 1975 Feb; 69(2): 239 - 46
  18. Williams RG, Jaffe RB, Condon VR, Nixon GW. Unusual features of pulmonary sling. *Am J Roentgenol* 1979 Dec; 133(6): 1065 - 9
  19. Rheuban KS, Ayres N, Still JG, Alford B. Pulmonary artery sling: a new diagnostic tool and clinical review. *Pediatrics* 1982 Apr; 69(4): 472 - 5
  20. Rheuban KS, Alford B, Sturgill BC. Pulmonary artery sling: a follow-up [letter]. *Pediatrics*

- 1982 Oct; 70(4): 655
21. Vogl TI, Diebold T, Bergmann C, Dohlemann C, Mantal K, Felix R, Lissner J. MRI in pre- and postoperative assessment of tracheal stenosis due to pulmonary artery sling. *J Comput Assist Tomogr* 1993 Nov-Dec; 17(6): 878 - 86
22. Capitanio MA, Ramos R, Kirkpatrick JA. Pulmonary sling: roentgen observations. *Am J Roentgenol Radium Ther Nucl Med* 1971 May; 112(1): 28 - 34
23. Tesler UF, Balsara RH, Niguidula FN. Aberrant left pulmonary artery (vascular sling): report of the five cases. *Chest* 1974 Oct; 66(4): 402 - 7
24. Parikh SR, Ensing GJ, Darragh RK, Caldwell RL. Rings, slings and such things: diagnosis and management with special emphasis on the role of echocardiography. *J Am Soc Echocardiogr* 1993 Jan-Feb; 6(1): 1 - 11
25. Van Son JA, Julsrud PR, Hagler DJ, Sim EK, Puga FJ, Schaff HV, Danielson GK. Imaging strategies for vascular rings. *Ann Thorac Surg* 1994 Mar; 57(3): 604 - 10
26. Maeda M, Grillo HC. Tracheal growth following anastomosis in puppies. *J Thorac Cardiovasc Surg* 1972 Aug; 64(2): 304 - 13
27. Couraud L, Moreau JM, Velly JF. The growth of circumferential scars of the major airways from infancy to adulthood. *Eur J Cardiothorac Surg* 1990; 4(10): 521 - 6
28. Maeda M, Grillo HC. Effect of tension on tracheal growth after resection and anastomosis in puppies. *J Thorac Cardiovasc Surg* 1973 Aug; 65(4): 658 - 68
29. Tsugawa C, Kimura K, Muraji T, Nishijima E, Matsumoto Y, Murata H. Congenital stenosis involving a long segment of the trachea: further experience in reconstructive surgery. *J Pediatr Surg* 1988 May; 23(5): 471 - 5
30. Idriss FS, DeLeon SY, Ilbawi MN, Gerson CR, Tucker GF, Holinger L. Tracheoplasty with pericardial patch for extensive tracheal stenosis in infants and children. *J Thorac Cardiovasc Surg* 1984 Oct; 88(4): 527 - 36
31. Dunham ME, Holinger LD, Backer CL, Mavroudis C. Management of severe congenital tracheal stenosis. *Ann Otol Rhinol Laryngol* 1994 May; 103(5Pt 1): 351 - 6
32. Cotter CS, Jones DT, Nuss RC, Jonas R. Management of distal tracheal stenosis. *Arch Otolaryngol Head Neck Surg* 1999 Mar; 125(3): 325 - 8
33. Backer CL, Mavroudis C, Dunham ME, Holinger LD. Reoperation after pericardial patch tracheoplasty. *J Pediatr Surg* 1997 Jul; 32(7): 1108 - 12
34. Tsang V, Murday A, Gillbe C, Goldstraw P. Slide tracheoplasty for congenital funnel-shaped tracheal stenosis. *Ann Thorac Surg* 1989 Nov; 48(5): 632 - 5
35. Grillo HC. Slide Tracheoplasty for long-segment congenital stenosis. *Ann Thorac Surg* 1994 Sep; 58(3): 613 - 21
36. Macchiarini P, Dulmet E, de Montpreville V, Mazmanian GM, Chapelier A, Dertevelle P. Tracheal growth after slide tracheoplasty. *J Thorac Cardiovasc Surg* 1997 Mar; 113(3): 558 - 66
37. Kutlu CA, Goldstraw P. Slide tracheoplasty for



- congenital funnelshaped tracheal stenosis (a 9-year follow-up of the first case). *Eur J Cardiothorac Surg* 1999 Jul; 16(1): 98 - 9
38. Laohapansang M, Phanchaipetch T, Kongsayreepong S, et al. Slide tracheoplasty for severe congenital long segment tracheal stenosis in infants: surgical and anesthetic management. *J Med Assoc Thai* 2002; 85 Suppl3: S1031 - 9